les précordiales droites...

2012 06

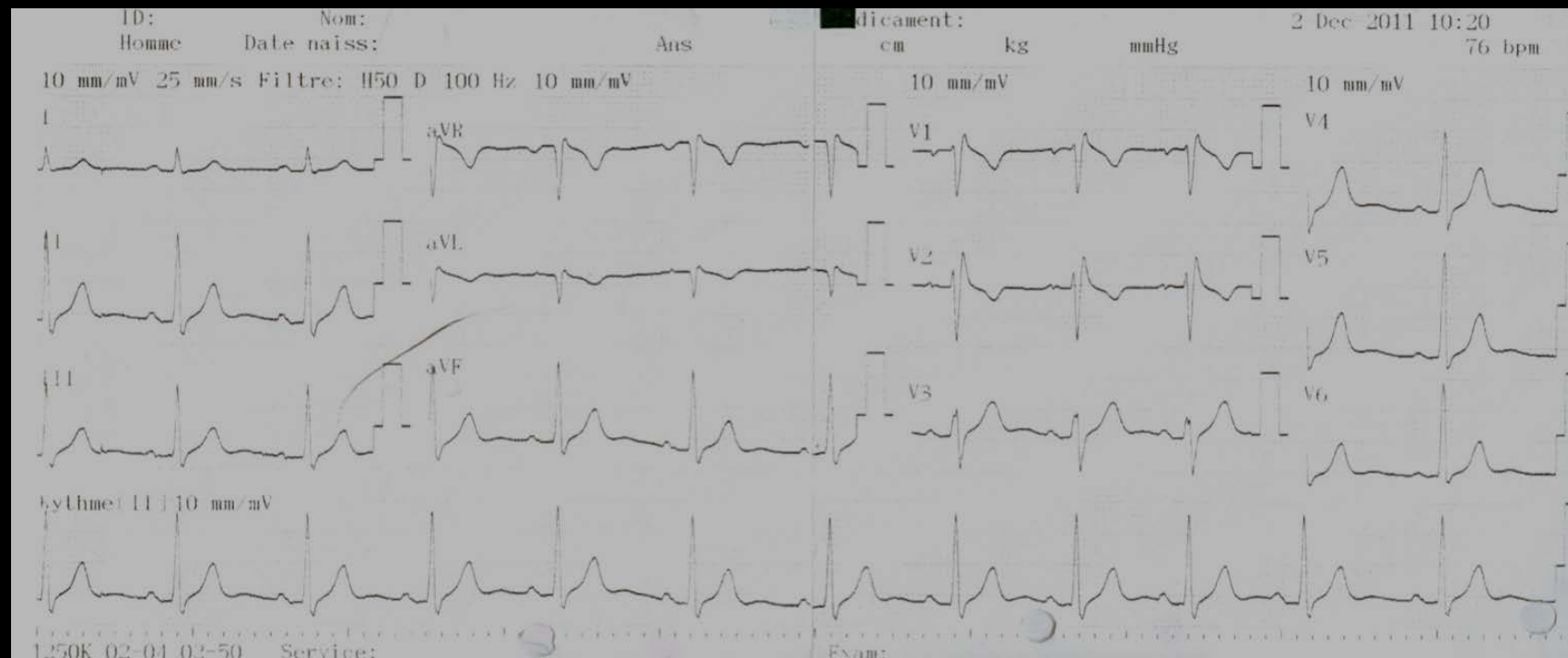

Test à la flécaïne



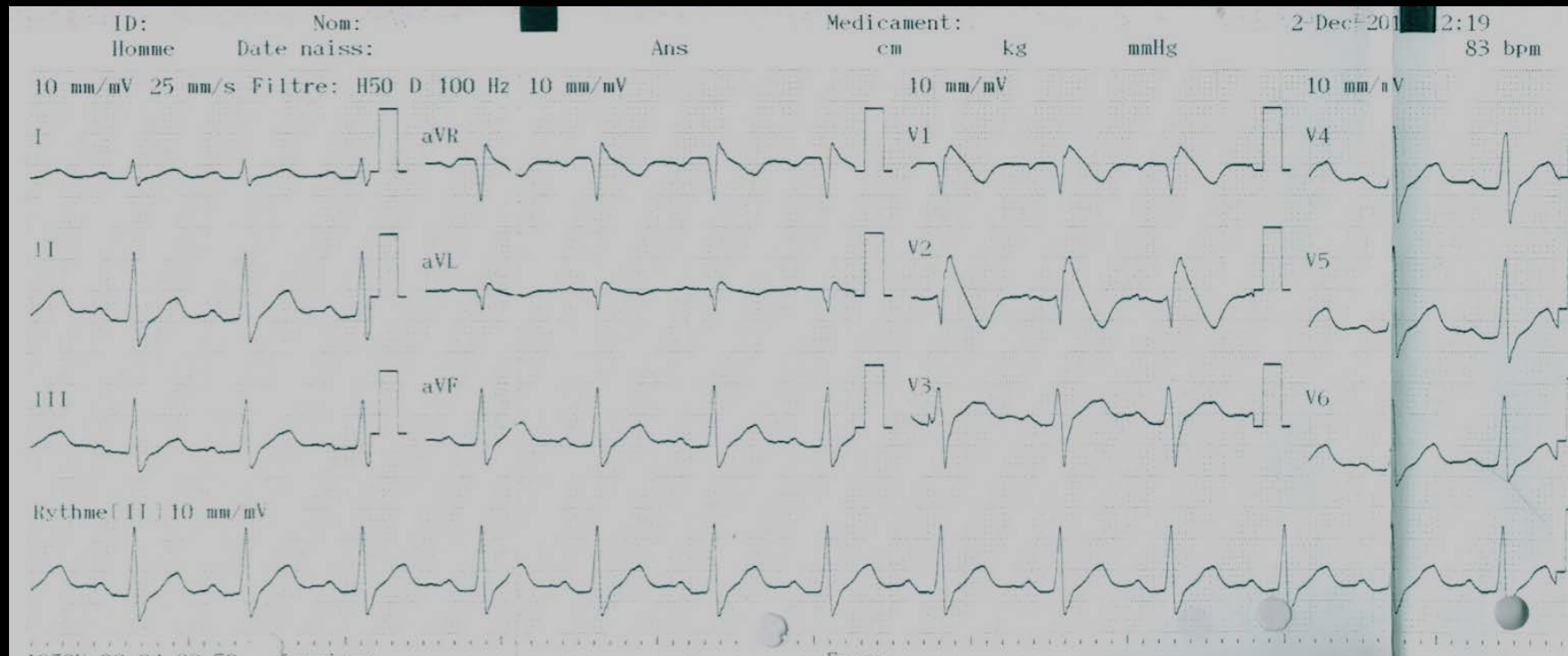

Diagnostic





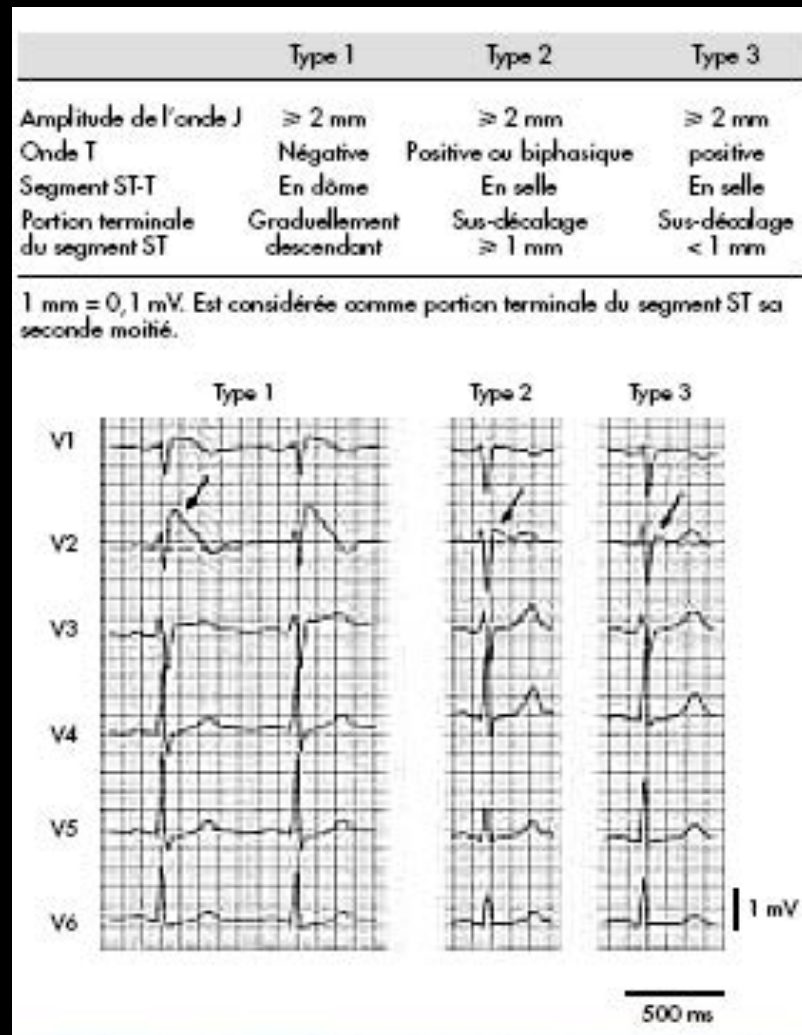

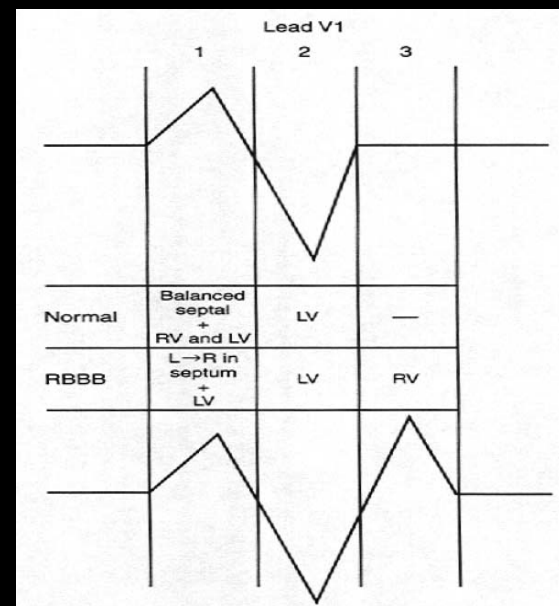

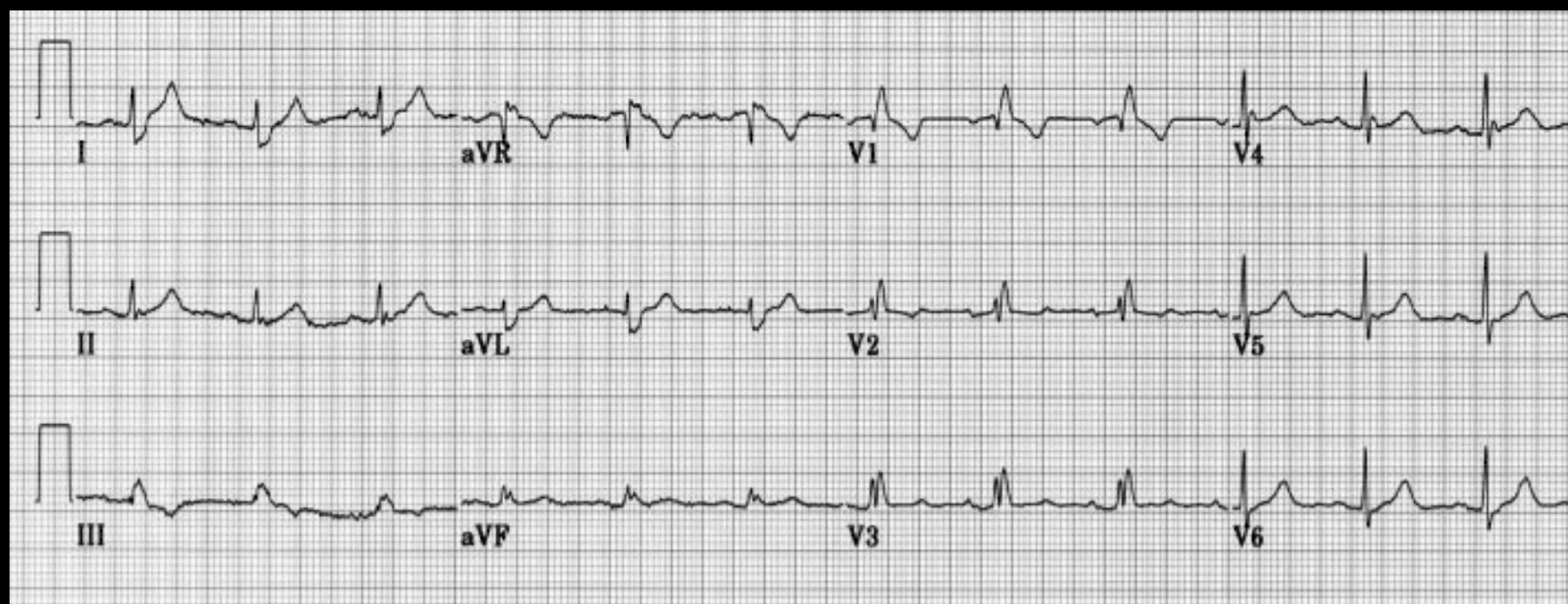

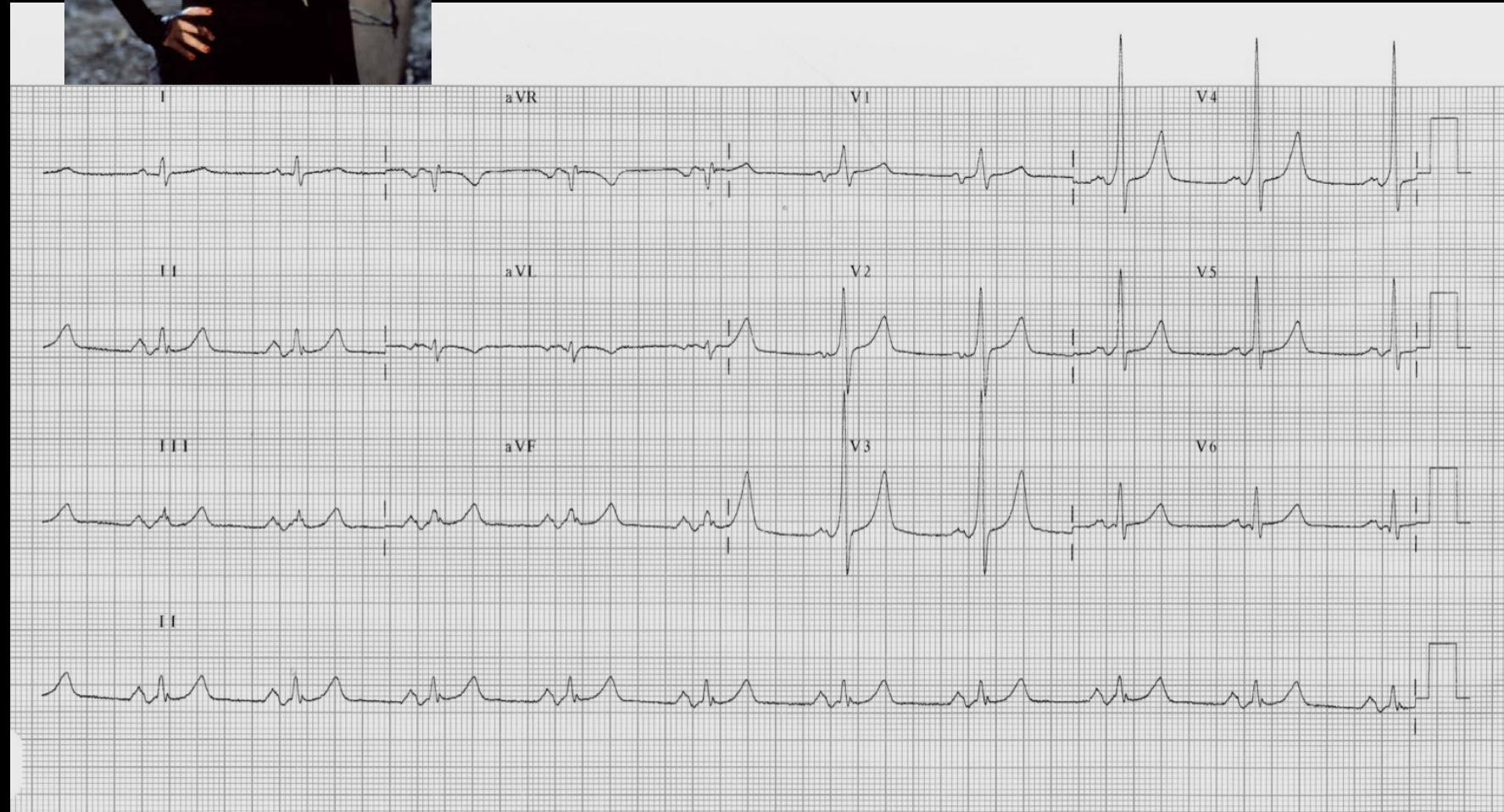

WPW : ECG



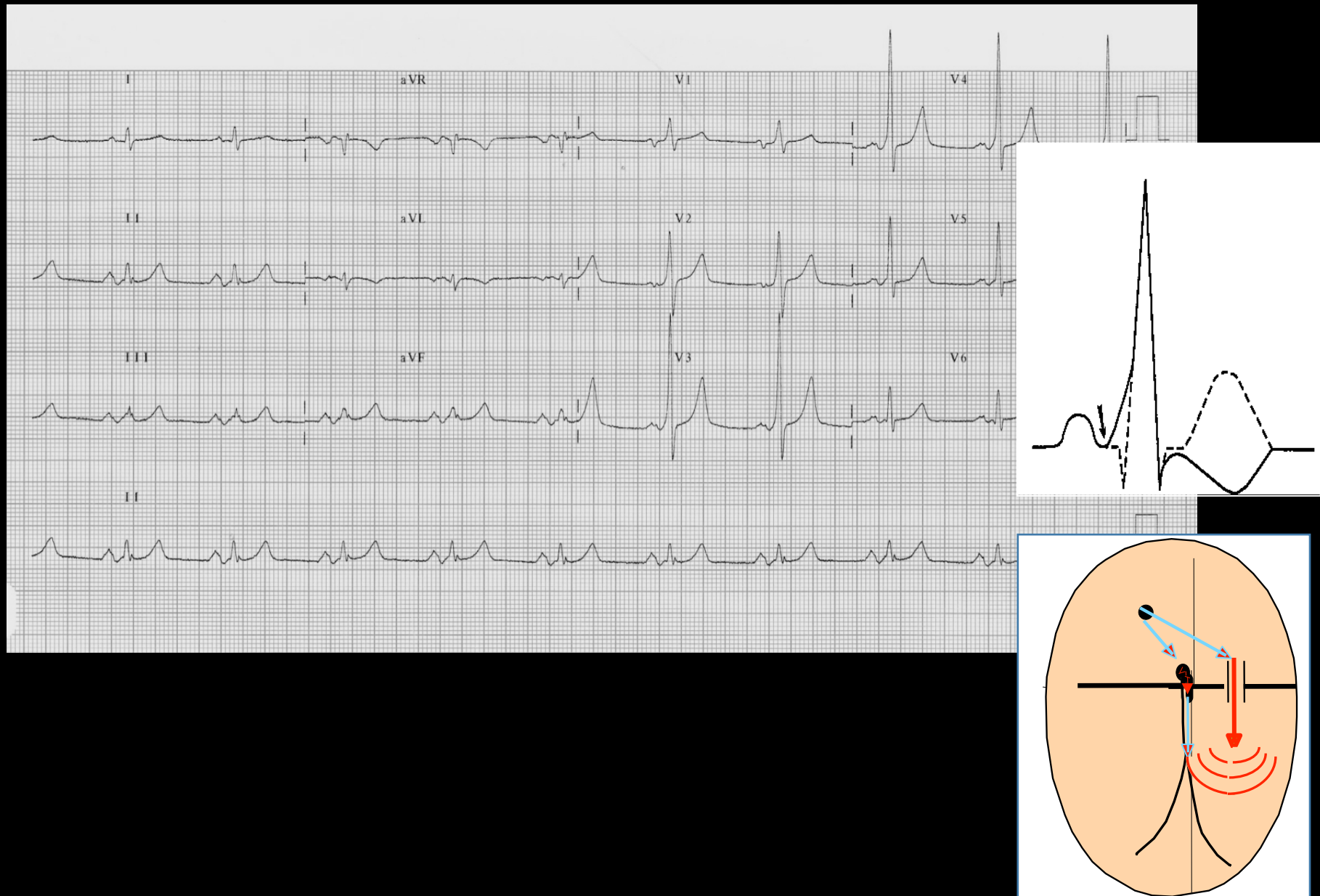

WPW : le risque

quels patients explorer ??



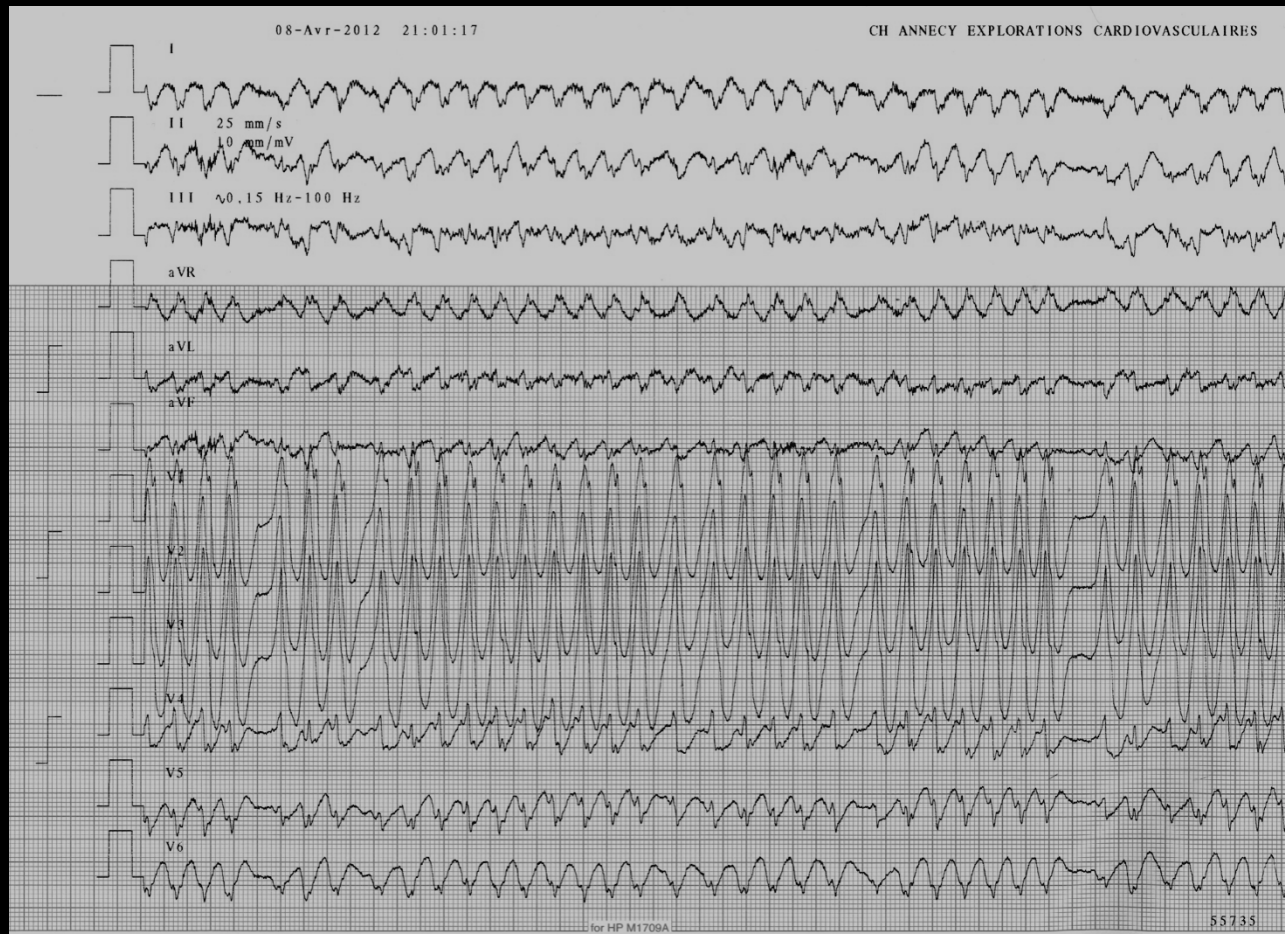

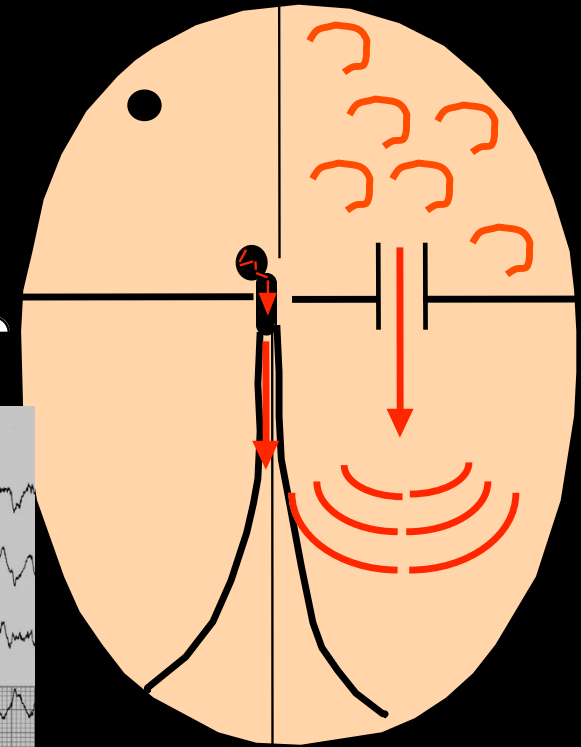

Sur 369 patients suivis 5 ans, 7% d'événement majeur, 1,4% ACR ou co

- Période réfractaire antérograde du fx courte
- fx multiples
- AVRT se dégradant en ACFA

EEP +/- ablation

